

The effect of *Foeniculum vulgare* (Fennel) hydroalcoholic extract on serum lipid profiles and liver enzymes in male rats fed a high cholesterol regimen

Gholam Ali Naderi^{1,2*}, Mehrdad Roghani³, Elham Esmaeil Jamaat⁴, Elham Zahedi⁵, Ashkan Sanaeirad⁴

- 1. Medicinal Plants Research Center, Shahed University, Tehran, Iran.
- 2. Department of Biochemistry, Faculty of Medicine, Shahed University, Tehran, Iran.
- 3. Neurophysiology Research Center, Shahed University, Tehran, Iran.
- 4. Department of Physiology, Faculty of Medicine, Shahed University, Tehran, Iran.
- 5. Department of Physiology, Tehran University of Medical Sciences, Tehran, Iran.

Abstract

Background and Objective: Currently, hyperlipidemia is a major health-threatening factor in developed and developing countries. Hyperlipidemia induced by high cholesterol (HC) diet rapidly increases the risk of cardiovascular and liver diseases. F. vulgare is used in traditional medicine for a wide range of ailments and has hepatoprotective, hypolipidemic and cardiovascular activities. This study was done to evaluate the effect of F. vulgare hydroalcoholic extract on serum lipid profiles and liver enzymes in adult Wistar rats.

Materials and Methods: In this experimental study, 28 male rats (190-220 g) were divided into four different groups including: Control, HC diet, Control plus Fennel extract, and Fennel extract-treated high cholesterol-fed groups. Rats were fed a high-cholesterol diet (HC group) or normal rat chow (control group) for 8 weeks. The extract was administered at a dose of 150 mg/kg, once daily for 3 weeks. The blood samples were collected from retroorbital sinus. Then, the measurements of serum biochemical parameters were performed. The data was analyzed by one-way ANOVA test.

Results: Our study showed that the levels of triglyceride (TG), total cholesterol, LDL, LDH, ALT, and ALP significantly increase in HC group and the level of HDL in HC group significantly decreases by HC diet compared to control group (p<0.001) after 8 weeks. The levels of TG, total cholesterol, LDL, LDH, ALT, and ALP significantly reduced by treatment with fennel extract and the level of HDL in fennel extract-treated HC-fed group was significantly higher compared to HC group (p<0.001).

Conclusion: The results from the present research showed hypolipidemic and hepatoprotective effects of F. vulgare that leads to protection of the liver and cardiovascular system from high cholesterol damage in rats.

Keywords: Foeniculum vulgare, Liver enzymes, Lipid profiles, Hypercholesterolemia

1. Introduction

C

urrently, hyperlipidemia is a major health-threatening factor in developed and developing countries. It has reached epidemic proportions globally and has been correlated with various

comorbidities, including dyslipidemia, fatty liver, as well as cardiovascular (CV) diseases such as heart failure (HF) and coronary heart disease (CHD) and diabetics (1, 2). In developed countries, most dyslipidemias are hyperlipidemias that is a very frequent metabolic disorder characterized by an increase in the rates of triglycerides (TG), total cholesterol (CT), low-density lipoproteins cholesterol (LDL-c) and a reduction of the high-density lipoprotein cholesterol (HDL-c) (3). Fatty liver disease (FLD) and hyperlipidemia are strongly correlated in patients and animal models (4). When energy intake exceeds energy expenditure, excessive cellular lipid accumulation occurs not only in adipose tissue but also in ectopic tissues such as liver. Therefore, excessive ectopic lipid deposition often disrupts normal cellular and physiological function, which if allowed proceeds unchecked, will lead to pathological progression. increased hepatic lipogenesis and serum fatty acids contribute to hyperlipidemia progression which cause the excessive accumulation of lipid in liver and result in fatty liver, impaired liver function, and eventually liver failure (5). Liver is an important organ in metabolism, secretion, and waste materials and plays a vital role in maintaining, implementing, and regulating homeostasis in the body and may be involved in several metabolic pathways for growth, to protect against diseases, nutrition supply, energy production, and reproduction. by liver damage, serum levels of many biochemical markers is increased such as alanine aminotransferase (ALT), aspartate aminotransferase (AST), alkaline phosphatase (ALP), cholesterol, bilirubin, triglyceride, and albumin (ALB) synthesis and total protein (TP) is decreased (6). Cardiovascular disease illustrates that hypercholesterolemia has a proatherogenic and direct effect on the myocardium and results in contraction dysfunction. High cholesterol diet rises LDH, CK and homocysteine which are cardiovascular indices (7).

For many decades, medicinal plants have been used to prevent or treat various diseases. They are used worldwide for their hypoglycemia, hypolipidemia or antioxidant activities (8). F. vulgare is an important medicinal plant which is cultivated in all country (9, 10). It is universally known as fennel. It is a traditional and popular herb has long been used as a medicine. Some studies showed that F. vulgare effectively controls numerous infectious disorders of bacterial, fungal, viral, mycobacterium, and protozoal. It has antioxidant, antitumor, chemopreventive, cytoprotective, hepatoprotective, hypoglycemic, and estrogenic activities (10). Some of the publications stated that F. vulgare has a special kind of memoryenhancing effect and can reduce stress (10, 11).

F. vulgare is an upright, branching perennial herb with soft, feathery, almost hair-like foliage, growing up to 6.6 ft (2 m) long. This plant looks like a dill. It has a green, sleek, and slippery stem with upright stiff branches and much-divided leaves in linear segments. Flowers are small, yellow, and found in large flattopped umbels. Fruits are oblong to ovoid. The fruits are elongation and have strong ribs. The most esteemed fennel seeds vary from three to five lines in length and are elliptical, slightly curved, and somewhat obtuse at the ends (10).

F. vulgare has been extensively used in traditional medicine for a wide variety of ailments. Its stem, fruit, leaves, seeds, and entire plant itself are medicinally used in different forms in the treatment of a range of diseases other health-related conditions (10, 12, 13). Phytochemical research carried out on *F. vulgare* has

led to the isolation of fatty acids, phenolic components, Flavonoids, hydrocarbons, volatile components, and several other classes of secondary metabolites from different part of it (10, 14). Dietary flavonoids are generally regarded as an important category of antioxidants in the human diet. Among the flavonoids found in F. vulgare, quercetin-3glucuronide, isoquercitrin, quercetin-3-arabinoside, kaempferol-3-glucuronide kaempferol-3and arabinoside, and isorhamnetin glucoside are major flavonoids in fruit (10, 15). These flavonoids exhibit significant antinociceptive and anti-inflammatory activities (10, 16). Many of phenolic components have antioxidant activities and hepatoprotective properties (10, 17) with decreased levels of AST, ALT and ALK-P (18).

Considering all above reports, the current investigation was carried out to evaluate the effect of hydroalcoholic extract of *F. vulgare* on serum lipid profiles and liver enzymes in HF diet male rats.

2. Materials and Methods

2.1. Animals

In this study, 28 male Wistar rats (190-220 g) were provided from Pasteur Institute of Iran. Animals were maintained in plastic cages with 12/12 h light/dark cycle at 21 \pm 2°C. These conditions were kept constant in all experiments. All the ethical issues were based on Ethical Committee of Shahed University Ethical Protocols in animal experiments.

2.2. Extraction

Fennel seeds were purchased from common market of medicinal herbs in Tehran and the Shahid Beheshti University verified the voucher codes (SUMS8034). To prepare the extract by maceration method, at first 100 grams of fennel seeds was weighed and after milling was poured into an Erlenmeyer flask. Then, 80% ethanol solution (Merck, Germany) was added four times more than the weight of the plant and kept for three to four days on the shaker at lab temperature. After this period, the mixture was passed through filter paper and the solvent extracts were evaporated on a watch glass at 45°C Ben Marie. Extract powder was obtained and kept at 4°C until to be used (19, 20).

2.3. Grouping and prescribing the extract

Rats were randomly divided into four different groups with 7 rats in each group, including:

A) Control: received standard pellet for 8 weeks.

B) HC: received high cholesterol diet for 8 weeks + 3 weeks (standard pellet+cholesterol 0.1%+ cholic acid 0.25%) (21).

C) Control plus Fennel extract: received normal standard pellet for 8 weeks and administration of the hydroalcoholic extract of Fennel through

intraperitoneal route at a dose of 150 mg/kg body weight for 3 weeks.

D) Fennel extract-treated high cholesterol-fed group: received high cholesterol diet for 8 weeks and administration of the hydroalcoholic extract of Fennel through intraperitoneal route at a dose of 150 mg/kg body weight for 3 weeks.

In order to adapt, rats were fed with diet (food and water) for 10 days. The extract was administrated into groups C and D once a day. Measurements of body weight were recorded before and after feeding with high cholesterol diet.

2.3. Experimental test

The blood samples were collected from retro-orbital sinus. Then, samples were centrifuged at 8000 rpm for 15 minutes at 4°C to separate the plasma. For further analysis, plasma is separated to proper transfer/storage tubes at -20°C. Then, plasma concentrations of total cholesterol, triglycerides, LDL, LDH, HDL and activities of plasma ALT, ALP were determined using diagnostic kits, supplied by Pars Azmoon according to manufacturer-provided standards and protocols.

2.4. Statistical analysis

The results were statistically analyzed using SPSS software. Several comparisons were made among the treatment and control groups by ANOVA. In all the tests, the criterion for statistical significance was considered to be p<0.05.

3. Results

Table 1 shows lipid profile levels after 8 weeks feeding with high cholesterol diet. As can be seen, the dietary fat feeding high cholesterol for 8 weeks increased the levels of TG, total cholesterol and LDLc and decreased the level of HDL in HC group compared to control group. Extract-treated high cholesterol-fed group significantly increased the level of HDL-c in group D compared to group C. On the other hand, Extract-treated high cholesterol-fed group significantly decreased the levels of TG, LDL-c and total cholesterol in group D compared to group C.

Fats	Triglyceride	Total cholesterol	HDL-c	LDL-c
Groups	(TG)	(mg/dl)	(mg/dl)	(mg/dl)
	(mg/dl)			
A	008 14 + 2 25 -	57.08 + 2.22 -	1575 - 055 -	20.0 + 1.76 -
A: control	228.14 ± 3.35 a	57.98 ± 2.33 a	157.5 ± 2.55 a	29.9 ± 1.76 a
B: Control+Fennel extract	203 ± 3.7 a	50.17 ± 2.14 a	169.82 ± 2.71 a	25.35 ± 1.75 a
C: HC	254.45 ± 4.24 b	107.37 ± 4.15 b	57.5 ± 2.14 b	41.56 ± 1.57 b
D: HC + Fennel extract	185.47 ± 3.56 a	81.14 ± 1.88 a	93.6 ± 2.31 a	32.31 ± 1.68 a

Table 1. Lipid profile levels in different groups

Values were expressed as means \pm S.E.M, n = 7. Different p-values are considered to be P < 0.001, a vs b, control vs HC or HC vs treatment.

3.1. Effect of normal and HC diet on entire body weights after 8 weeks

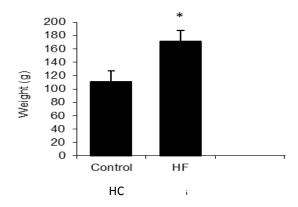

Figure 1. Effect of normal and HC diet on entire body weights. Body weight was significantly increased in rats fed on the HC diet during 8 weeks compared with controls. Values were significantly different compared to normal weight *P < 0.05.

Body weight was significantly increased in rats on the HC diet compared to control (p<0.05) (Figure 1).

3.2. Plasma TG levels before and after treatment with the hydroalcoholic extract of fennel

Figure 2 shows a significant increase in TG level in HC group compared to control group (p<0.001) and it was significantly lower in extract-treated high cholesterol-fed group compared to HC group (p<0.001). In addition, there was a significant reduction in extract- treated control group compared to control group (p<0.001).

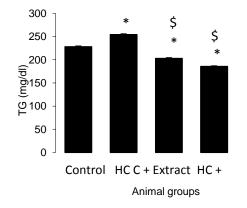

Figure 2. Plasma TG levels before and after treatment with the hydroalcoholic extract of fennel. For each group, p<0.001(as compared to control) and p<0.001(as compared to HC group).

3.3. Plasma TC levels before and after treatment with the hydroalcoholic extract of fennel

Figure 3 shows a significant increase in TC level in HC group compared to control group (p<0.001) and it was significantly lower in extract-treated control group compared to control group (p<0.001). Furthermore, there was a significant decline in extract-treated high cholesterol-fed group compared to HC group (p<0.001).

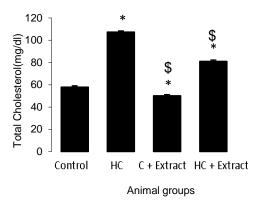

Figure 3. Plasma TC levels before and after treatment with the hydroalcoholic extract of fennel. For each group, p<0.001(as compared to control) and p<0.001(as compared to HC group).

3.4. Plasma LDL-c levels before and after treatment with the hydroalcoholic extract of fennel

Figure 4 shows a significant increase in LDL-c level in HC group compared to control group (p<0.001) and it was significantly lower in Extract-treated control group compared to control group (p<0.001). Furthermore, there was a significant decline in Extract-treated high cholesterol-fed group compared to HC group (p<0.001).

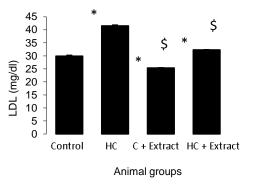

Figure 4. Plasma LDL-c levels before and after treatment with the hydroalcoholic extract of fennel. For each group, p<0.001(as compared to control) and p<0.001(as compared to HC group).

3.5. Plasma HDL-c levels before and after treatment with the hydroalcoholic extract of fennel

Figure 5 shows a significant decrease in HDL-c levels in HC group compared to control group (p<0.001) and it was significantly higher in extract-treated control group compared to control group (p<0.001). Furthermore, there was a significant increase in extract-treated high cholesterol-fed group compared to HC group (p<0.001).

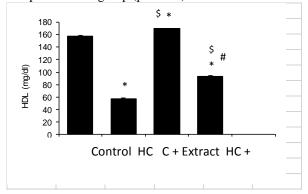

Figure 5. Plasma HDL-c levels before and after treatment with the hydroalcoholic extract of fennel. For each group, * p<0.001(as compared to control), \$ p<0.001(as compared to HC group) and # p<0.001(as compared to C + Extract group)

3.6. Plasma ALT levels before and after treatment with the hydroalcoholic extract of fennel

Figure 6 shows a significant increase in ALT levels in HC group compared to control group (p<0.001) and there was a low reduction in Extract-treated control group compared to control group. In addition, there was a significant decline in Extract-treated high cholesterol-fed group compared to HC group (p<0.001).

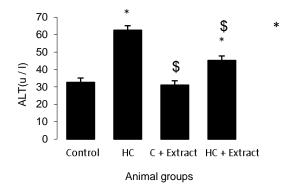

Figure 6. Plasma ALT levels before and after treatment with the hydroalcoholic extract of fennel. For each group, * p<0.001(as compared to control), \$ p<0.001(as compared to HC group)

3.7. Plasma ALP levels before and after treatment with the hydroalcoholic extract of fennel

Figure 7 shows a significant increase in ALP levels in HC group compared to control group (p<0.001) and it was lower in extract-treated control group compared to control group (p<0.001). Furthermore, there was a significant decline in extract-treated high cholesterolfed group compared to HC group (p<0.001).

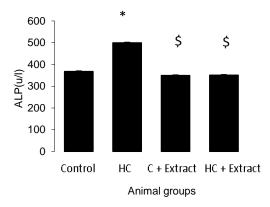

Figure 7. Plasma ALP levels before and after treatment with the hydroalcoholic extract of fennel. For each group, * p < 0.001(as compared to control), p < 0.001(as compared to HC group)

3.8. Plasma LDH levels before and after treatment with the hydroalcoholic extract of fennel

Figure 8 shows a significant increase in LDH levels in HC group compared to control group (p<0.001) and it was lower in Extract-treated control group compared to control group (p<0.001). Furthermore, there was a significant decline in Extract-treated high cholesterolfed group compared to HC group (p<0.001).

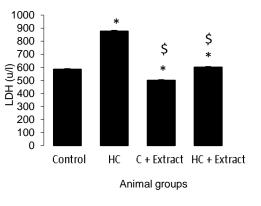

Figure 8. Plasma LDH levels before and after treatment with the hydroalcoholic extract of Fennel. For each group, * p < 0.001(as compared to control), \$ p < 0.001(as compared to HC group)

4. Discussion

Studies have demonstrated that overproduction or deficiency in lipoproteins leads to a disorder of lipoprotein metabolism so-called dyslipidemia, which is determined by an increase in serum total cholesterol, low-density lipoprotein cholesterol, and triglyceride levels, and decrease in high-density lipoprotein cholesterol (22). Hyperlipidemia induced by high-fat diet escalates the risk of cardiovascular and liver diseases (1). Also, medicinal plants have long been used throughout the world to prevent various diseases. Thus, this study evaluates the potential effects of fennel hydroalcoholic extract on serum lipid profiles and changes in the activities of ALT and ALP indicators of liver cell and tissue damage and LDH levels.

The obtained results showed that body weight increased significantly in the HF diet group compared to the normal group (Figure 1), it is a result in line with study by Xu et al and Kamal et al (2, 23). Obesity resulting from overconsumption of the HF diet since it facilitates the development of a positive energy balance leading to an increase in visceral fat deposition; this led to specifically abdominal obesity (22).

This study illustrated a HF diet with a significant increase in serum TC, TG, LDL, LDH levels and a significant decrease in serum HDL level, which is line with study of Amin et al and Woo et al and Al-Muzafar (2, 7, 24). Lipid in adipose tissue are largely derived from TG especially during HF diet feeding. The increased serum LDL level in HF rats has been recorded. This fact was explained by the decreased HDL level, thus the reverse cholesterol transport is decreased from the blood stream via liver (25). In addition, high cholesterol diet increases lipid profiles like TG, TC, and LDL. As well, it disturbs cardiac markers such as LDH. These factors interfere with endothelial dysfunction and increase the risk of cardiovascular disorders (7). TC, TG, LDL and LDH levels are significantly decreased by fennel extract and serum HDL level increased in HF treated extract group compared with HF group (Figures 2, 3, 4, 5, 8). The result is in line with study of Shahat et al (25). This result indicated that the constitution of fennel extract is appropriate to improve blood lipid profile by increasing HDL level and stimulating the reverse cholesterol transport from the blood steam via the liver. Also, the fennel is capable of delaying upper gastrointestinal transit that decreases fat absorption (25). Moreover, flavonoids and phenolic compounds of fennel have anti-hyperlipidemic action by regulation of blood lipids (22).

This study showed that there is a significant increase in the activity of enzymes ALP and ALT in the HF diet group compared to control rats (Figures 6 and 7). The result is in line with studies by Keskin et al and Amin et al (2, 26). Liver is bombarded by the free fatty acids that pour out of the adipose tissue into the portal blood. This can directly cause inflammation within the liver cells and releases further proinflammatory cytokines, leads to more hepatocyte injury and affects the integrity of liver cells (2). Administration of fennel extract decreases significantly the activity of ALP and ALT in extracttreated HF rats compared to HF group (Figures 6 and 7). The result is in line with studies of Parsayan et al and Ozbec et al (18, 27). Many phenolic components and fennel flavonoids have antioxidant activities and hepatoprotective properties by decreasing ALP and ALT levels (10, 16, 17).

Conclusion

To conclude, *F. vulgare* has a promising effect on hyperlipidemia and prevents cardiovascular disorders and also protects the liver against hypercholesterolemia.

References

- 1. Artham SM, Lavie CJ, Milani RV, Ventura HO. The obesity paradox: impact of obesity on the prevalence and prognosis of cardiovascular diseases. Postgraduate Medicine 2008;120(2):34-41.
- 2. Amin KA, Nagy MA. Effect of Carnitine and herbal mixture extract on obesity induced by high fat diet in rats. Diabetology & Metabolic Syndrome 2009;1(1):17.
- 3. Capewell S, Ford ES, Croft JB, Critchley JA, Greenlund KJ, Labarthe DR. Cardiovascular risk factor trends and potential for reducing coronary heart disease mortality in the United States of America. Bulletin of the World Health Organization 2010;88(2):120-30.
- 4. Qin R, Zhang J, Li C, Zhang X, Xiong A, Huang F, et al. Protective effects of gypenosides against fatty liver disease induced by high fat and cholesterol diet and alcohol in rats. Archives of Pharmacal Research 2012;35(7):1241-50.
- Rahman MM, Alam MN, Ulla A, Sumi FA, Subhan N, Khan T, et al. Cardamom powder supplementation prevents obesity, improves glucose intolerance, inflammation and oxidative stress in liver of high carbohydrate high fat diet induced obese rats 2017;16(1):151.
- Tahmasebi M, Sadeghi H, Nazem H, Kokhdan EP, Omidifar N. Hepatoprotective effects of Berberis vulgaris leaf extract on carbon tetrachloride-induced hepatotoxicity in rats. Journal of Education and Health Promotion 2018;7:147.

- 7. Al-Muzafar HM, Amin KA. Efficacy of functional foods mixture in improving hypercholesterolemia, inflammatory and endothelial dysfunction biomarkers-induced by high cholesterol diet. Lipids in Health and Disease 2017;16(1):194.
- 8. Fidele N, Joseph B, Emmanuel T, Theophile D. Hypolipidemic, antioxidant and antiatherosclerogenic effect of aqueous extract leaves of Cassia. occidentalis Linn (Caesalpiniaceae) in diet-induced hypercholesterolemic rats. BMC Complementary and Alternative Medicine 2017;17(1):76.
- Muckensturm B, Foechterlen D, Reduron JP, Danton P, Hildenbrand M. Phytochemical and chemotaxonomic studies of Foeniculum vulgare. Biochemical Systematics and Ecology 1997;25(4):353-8.
- 10. Badgujar SB, Patel VV, Bandivdekar AH. Foeniculum vulgare Mill: a review of its botany, phytochemistry, pharmacology, contemporary application, and toxicology. BioMed Research International 2014;2014:842674.
- 11. Koppula S, Kumar H. Foeniculum vulgare Mill (Umbelliferae) attenuates stress and improves memory in wister rats. Tropical Journal of Pharmaceutical Research 2013;12(4):553-8.
- 12. Ghorbani A. Studies on pharmaceutical ethnobotany in the region of Turkmen Sahra, north of Iran (Part 1): general results. Journal of Ethnopharmacology 2005;102(1):58-68.
- 13. Jabbar A, Raza MA, Iqbal Z, Khan MN. An inventory of the ethnobotanicals used as anthelmintics in the southern Punjab (Pakistan). Journal of Ethnopharmacology 2006;108(1):152-4.
- 14. Rasul A, Akhtar N, Khan BA, Mahmood T, Uz Zaman S, Khan HM. Formulation development of a cream containing fennel extract: in vivo evaluation for anti-aging effects. Die Pharmazie 2012;67(1):54-8.
- 15. Kunzemann J, Herrmann K. [Isolation and identification of flavon(ol)-O-glycosides in caraway (Carum carvi L.), fennel (Foeniculum vulgare Mill.), anise (Pimpinella anisum L.), and coriander (Coriandrum sativum L.), and of flavon-C-glycosides in anise. I. Phenolics of spices (author's transl)]. Zeitschrift fur -Forschung Lebensmittel-Untersuchung und 1977;164(3):194-200.

- Nassar MI, Aboutabl E-sA, Makled YA, El-Khrisy E-D, Osman AF. Secondary metabolites and pharmacology of Foeniculum vulgare Mill. Subsp. Piperitum. Revista Latinoamericana de Química. 2010;38(2):103-12.
- 17. Parejo I, Jauregui O, Sánchez-Rabaneda F, Viladomat F, Bastida J, Codina C. Separation and characterization of phenolic compounds in fennel (Foeniculum vulgare) using liquid chromatography-negative electrospray ionization spectrometry. Journal tandem mass of Agricultural and Food Chemistry. 2004;52(12):3679-87.
- Ozbek H, Ugras S, Dulger H, Bayram I, Tuncer I, Ozturk G, et al. Hepatoprotective effect of Foeniculum ulgare essential oil. Fitoterapia 2003;74(3):317-9.
- 19. Kooti W, Mansouri E, Ghasemiboroon M, Harizi M, Ashtary-Larky D, Afrisham R. The Effects of Hydroalcoholic Extract of Apium graveolens Leaf on the Number of Sexual Cells and Testicular Structure in Rat. Jundishapur Journal of Natural Pharmaceutical Products 2014;9(4):e17532.
- Mansouri E, Kooti W, Bazvand M, Ghasemi Boroon M, Amirzargar A, Afrisham R, et al. The Effect of Hydro-Alcoholic Extract of Foeniculum vulgare Mill on Leukocytes and Hematological Tests in Male Rats. Jundishapur Journal of Natural Pharmaceutical Products 2015;10(1):e18396.
- 21. Piri M, Shahin M, Oryan S. The effects of Anethum on plasma lipid and lipoprotein in normal and diabetic rats fed high fat diets. Journal of Shahrekord Uuniversity of Medical Sciences 2010;11(4):15-25.
- 22. Garg C, Ansari SH, Khan S, A., Garg M. Effect of Foeniculum vulgare Mill Fruits in Obesity and Associated Cardiovascular Disorders Demonstrated in High Fat Diet Fed Albino Rats. Journal of Pharmaceutical and Biomedical Sciences 2011.
- 23. Xu RY, Wan YP, Tang QY, Wu J, Cai W. The effects of high fat on central appetite genes in Wistar rats: a microarray analysis. Clinica chimica acta. International Journal of Clinical Chemistry 2008;397(1-2):96-100.
- 24. Woo MN, Bok SH, Lee MK, Kim HJ, Jeon SM, Do GM, et al. Anti-obesity and hypolipidemic effects of a proprietary herb and fiber combination (S&S PWH) in rats fed high-fat diets. Journal of Medicinal Food 2008;11(1):169-78.

- 25. Shahat AA, Ahmed HH, Hammouda FM, Ghaleb H. Regulation of Obesity and Lipid Disorders by Foeniculum vulgare Extracts and Plantago ovata in High-fat Diet-induced Obese Rats. American Journal of Food Technology 2012;7:622-32.
- 26. Keskin E. Effects of L-Carnitine on Liver Enzymes in Rats Fed Cholesterol Rich Diet. Animal and Veterinary Sciences 2015; 3(4):117-119
- 27. Parsaeyan N. The Effect of Foeniculum VULgare (Fennel) Extract on LIpid Profile, Lipid Peroxidation and Liver Enzymes of Diabetic Rat. Iranian Journal of Diabetes and Obesity 2016;8(1):24-9.